Transcutaneous Randomized Pulsed Radiofrequency Application For Spine Pain Conditions: A Case Series

Jorge DdMF^{1,2*}, Rohof OJJM³, Jorge MBF⁴, Teixeira A⁵, de Oliveira CAA⁶, Sobreiro P^{2,7}, Santos D^{2,7}, Huber SC² and Lana JFSD^{2,7,8,9,10}

¹Instituto Regenem de Medicina Avançada, rua Bandeira Paulista 716 cj 91 e 92. São Paulo, Brazil

²Regenerative Medicine, Orthoregen International Course, Indaiatuba 13334- 170, SP, Brazil

³Pain Clinic, Orbis Medical Centre, Sittard Geleen, The Netherlands

⁴Instituto Sensus de Medicina, rua Bandeira Paulista 716 cj 42, São Paulo - Brazil

5Clinica de Dor, R. São João de Brito 610, 4100-455 Porto, Portugal

⁶Orthopedics, ABCOliveira Medical Clinic, São Paulo 03310-000, SP, Brazil

⁷Department of Orthopedics, Brazilian Institute of Regenerative Medicine (BIRM), Indaiatuba 13334-170, SP, Brazil

⁸Medical School, Max Planck University Center (UniMAX), Indaiatuba, SP 13343-060, Brazil

⁹Clinical Research, Anna Vitória Lana Institute (IAVL), Indaiatuba, SP 13334-170, Brazil

¹⁰Medical School, Jaguariúna University Center (UniFAJ), Jaguariúna, SP 13820-000, Brazil

*Corresponding Author:

Jorge DdMF,

¹Instituto Regenem de Medicina Avançada, rua Bandeira Paulista 716 cj 91 e 92. São Paulo, Brazil

²Regenerative Medicine, Orthoregen International Course, Indaiatuba 13334- 170, SP, Brazil

Received Date: 23 Dec 2024 Accepted Date: 02 Janu 2025 Published Date: 08 Janu 2025

Citation:

Jorge DdMF. Transcutaneous Randomized Pulsed Radiofrequency Application For Spine Pain Conditions: A Case Series. Annals of Clinical and Medical Case Reports 2025; 14: 1-7

1. Abstract

Transcutaneous Randomized Pulsed Radiofrequency (PRF-STP) is a non- invasive therapeutic approach increasingly explored for managing spine-related pain, particularly in cases involving disc herniations and degenerative spine conditions. This case series examines the outcomes of four patients treated with PRF-STP for varying spine pathologies, including lumbar and cervical disc herniations, lumbar stenosis, and radiculopathy. All patients had previously undergone conventional conservative therapies without satisfactory improvement and were unwilling or unable to undergo invasive procedures. Treatment involved the application of electromagnetic fields through adhesive skin patches at targeted sites, providing pain relief and functional improvement. Patients underwent three sessions of PRF-STP, with follow-up assessments showing significant reductions in pain (VAS 0 in most cases), improvement in movement, and restoration of normal daily activities. Follow-up MRI scans demonstrated positive structural changes in the treated discs. Although long- term recurrence occurred in one case, the patient remained active without functional limitations. PRF-STP offers a promising, minimally invasive alternative for patients seeking to avoid surgery, though further studies with larger cohorts and longer follow-up periods are necessary to establish more robust evidence of its efficacy. This technique could become an important adjunct in managing chronic spinal pain conditions, offering patients an option with minimal risk and hospital demands.

2. Keywords:

transcutaneous pulsed radiofrequency, spine pain, disc herniation, non-invasive therapy

3. Introduction

Pulsed Radiofrequency (PRF, frequency 420,000 Hz) has been widely used in the treatment of chronic and acute pain conditions since its invention by Menno Sluijter in 1998. It has shown promising results, particularly when applied with specific needles or cannulas that have an active, non-insulated tip, allowing electromagnetic fields to be generated percutaneously. The energy is delivered in pulses, with distinct periods of silence between discharges. These parameters, including voltage, frequency, and pulse width, are precisely controlled by a PRF generator connected to the cannulas or skin electrodes [1,2]. PRF was developed as a safer alternative to continuous RF, which often reaches higher temperatures. PRF typically maintains tissue temperatures between 39-42°C, avoiding the risks of ablation associated with temperatures above 43°C [3,4]. Numerous investigations, including case reports, clinical studies, and randomized controlled trials (RCTs) have demonstrated the positive effects of PRF not only on neural tissues but in many other areas as well. The exact mechanism of action of PRF involves neuromodulation through the electromagnetic field generated between the dispersive (grounding) electrode and the active electrode (cannula). This field primarily targets C and A-delta fibers, which are involved in pain transmission [5]. PRF inhibits pain signaling, stimulates descending inhibitory pathways in the posterior horn of the spinal cord (specifically the serotoninergic

and noradrenergic systems) [6], and exerts anti-inflammatory effects by modulating microglial activity in the central nervous system [7].

Intra-articular PRF has been shown to deliver satisfactory results, even when the needle is positioned at a considerable distance from the afferent nerves [8]. These findings suggest that PRF may exert anti-inflammatory effects on immune cells, broadening its potential applications. PRF's anti-inflammatory actions are achieved by reducing the accumulation of pro-inflammatory cytokines, such as IL-1b, IL-6, TNF-alpha, and MMP-3 at the treatment site while promoting the release of anti-inflammatory cytokines, including IL-10 and IL-17 [8-11]. The core mechanism was further clarified through studies on PRF's effects in a standard muscle injury model in rats, demonstrating that PRF's electromagnetic field reduces oxidative stress by recombining radical pairs, as noted by Brasil et al. [12]. Posteriorly, Menno Sluijter and colleagues published a paper proposing that PRF may facilitate "functional restoration" by modulating inflammation and tissue healing [13]. This anti-inflammatory, redox-based effect of PRF enhances the cellular and articular environment, supporting chondral tissue health and neural regeneration [14]. Its applications are broad, and its combination with orthobiologic products, as described by Jorge et al. in 2022 [15], offers new therapeutic possibilities for challenging clinical cases such as chronic pain [16], advanced osteoarthritis, chronic tendinopathies, frozen shoulder, peripheral neuropathies, discopathies (with or without herniation), and degeneration of the cervical, thoracic, and lumbar spine joints [2, 16-18]. In spinal applications, PRF can target joints (through medial branch block or facet denervation) or be applied near the dorsal root ganglion (DRG), activating anti-inflammatory pathways in the posterior horn of the spinal cord and the neural cellular microenvironment. Multiple studies have described these effects in detail [2, 8, 15-19], which may account for the significant clinical improvements seen with minimally invasive or transcutaneous PRF applications, with minimal risks. Intradiscal applications of PRF have also been reported [20], and these procedures can be performed in outpatient settings without the need for anesthesia. A new update of the pulsed radiofrequency technique was later also developed by Menno Sluijter in partnership with Alexandre Teixeira, from Portugal in 2016, offering a randomized way to deliver pulsed radiofrequency energy, called STP (Sluijter Teixeira Poisson). Sluijter and Teixeira introduced this irregular burst type of pulsed RF with irregular (Poisson-type) distribution of time between pulses and pulse width. Irregular pulses might have an enhanced biological effect. Cells around the electrode might recognize regular pulses as "non-self" stimuli, that could be ignored, contrary to the irregular burst type PRF STP. Other electrotherapy modalities like spinal cord stimulation and TENS nowadays also use irregular rhythms with better clinical results. In PRF STP, random electromagnetic field actions would be able to promote pain inhibition by stimulating long-term depression (LTD) and down- regulate long-term potentiation (LTP) which would cause pain intensification [21]. The wide variance of stimulus delivery could be associated with the maintenance of LTD, as described by Migliore et al in 1999 [22].

According to clinical and experimental observations, the developers noticed that normally the effects of pulsed radiofrequency occur in 4 phases described by Sluijter. The initial phase, called "Stunning phase" a remarkable improvement that usually lasts 2 to 3 days, followed by a phase of discomfort, where symptoms can reappear lasting about 3 weeks; the third is the effective phase showing the positive results that can remain up to 6 to 8 months or even years. And in the last phase, fourthrecurrence of pain and symptoms may occur, however, some patients had a positive response without recurrence [13]. A clinical prospective study evaluated approaches in patients with chronic shoulder pain. Physiotherapy-guided treatment was compared to interventional pain treatment with radiofrequency nerve stimulation (PRF) before exercise therapy. Movement and function were evaluated through a questionnaire with a 6-month follow-up. The study included 98 patients (33 in the physiotherapy group and 65 in the PRF group). The results indicate that PRF treatment combined with physiotherapy appears to improve shoulder function more effectively than physiotherapy alone. In patients with chronic pain and reduced shoulder mobility (65%), PRF treatment significantly relieved pain and enhanced functional outcomes. Additionally, short-term pain relief and functional improvement were observed over 8-12 weeks in patients with chronic rotator cuff lesions. In conclusion, PRF can be performed in an outpatient setting and offers clinicians an alternative or complementary approach to oral drug therapy and intra-articular injections. Furthermore, it may serve as a valuable treatment option for patients who are either unfit or unwilling to undergo surgical intervention [23]. Building on the work of Nordenstrom (Karolinska Institute, Sweden) [24], who reported promising results with electrotherapy in patients with malignancies based on the hypothesis that the electrical resistivity of the blood vessel wall is significantly higher than that of the blood itselfthus allowing the vascular tree to propagate electric fields-Sluijter and Teixeira treated several patients with intravenous PRF and successfully published four case reports on this treatment [25]. Sumintra Rampersad (Radboud University, Nijmegen, The Netherlands) conducted a finite computer simulation to calculate the strength of the electric field generated by intravenous PRF. Her findings indicated that a field strength of 200 V/m was effective, with this field strength extending approximately 5 to 6 cm around the active tip of the electrode [26]. Notably, cells naturally communicate via electric fields ranging from 50 to 250 V/m, which falls within the physiological range [27]. After intravenous PRF was outdated, Sluijter and Teixeira introduced the transcutaneous PRF, whereby E fields of 50-250V/m could be applied in two ways:

- Locally, on a body region (shoulder or knee joint, liver etc), by placing the skin electrodes over the inflamed area. Two 2 positive RCT's have been published by Taverner et al [24, 28]
- 2. Systemically, by placing the electrodes over the axillary artery and the forearm, and all the immune cells in the blood passing through the PRF electric field are being exposed, having an effect in the whole body.

TCPRF, or Redox PRF, offers a low-risk treatment option for joints, peripheral nerves, and conditions related to oxidative stress, without relying on high temperature peaks. By using special adhesive plates on the skin, TCPRF generates an electromagnetic field that can target specific tissue compartments, such as joints or other affected areas. While

Volume 14 Issue 2

the use of needles and cannulas in PRF has already been demonstrated as a safe and effective option, as evidenced by a comprehensive review of more than 200 articles presented by Vanneste et al. in 2017 [2], the transcutaneous application of PRF presents an even less invasive and risk-free alternative for patients where needle-based treatments may be a hindrance. Furthermore, TCPRF may serve as a more patient-friendly option, offering a non-invasive first line of treatment before considering more invasive procedures. It has the potential to be a primary treatment choice, especially for patients looking to avoid punctures or more aggressive interventions. We applied this technique in some clinical conditions with very interesting results, presented below.

4. Case 1: Lumbar Root Pain

S.M.M., a 45-year-old woman, was referred to our clinic in São Paulo/ SP, Brazil, with complaints of low back pain radiating to the right lower limb (MID), accompanied by paresthesias and worsening pain with exertion. She rated her pain as VAS 8, which significantly limited her ability to engage in sports and physical activities. After 6 months of pain, she had already undergone physiotherapy, taken medications such as antiinflammatories, muscle relaxants, and 75 mg of pregabalin at night, and participated in postural reorientation training, all without improvement. The patient had good weight distribution, eating, and bowel habits, but reported slightly poor sleep, which she associated with her pain. She was also referred for therapy to address her anxiety. On physical examination, a positive Lasègue sign was noted at 30 degrees of MID elevation, with preserved reflexes but slightly decreased strength in the right leg (grade IV in the L5 and S1 myotomes). Paravertebral low back pain was present in the L4-5 and L5-S1 areas, with pain worsening during forced flexion of the spine, sitting, and with the Valsalva maneuver. Relief was reported with stretching and static standing. Segment degeneration was classified as Pfirmann IV, and the hernia was classified by the Michigan State University (MSU) system as 3B (Figure 1 A and B). MRI revealed a right paramedian extruded disc herniation at L5-S1 with dural and descending root compression of S1, along with segmental degeneration, an arthrosynovial cyst, and right

isthmian lysis (Figure 1 C and D). Although surgery was recommended by other colleagues, the patient was highly reluctant to undergo any invasive procedure, including minimally invasive or endoscopic surgery, due to severe anxiety and an uncontrollable fear of needles. She was already receiving psychiatric care but remained unsuitable for interventions involving cannulas or needles. Given these limitations and with her consent, we opted to apply transcutaneous STP Radiofrequency as a therapeutic alternative. Medium adhesive plates were placed on the lumbar spine at the level of the hernia and along the sciatic path in the right buttock, where the pain radiated. A Spring2® generator with medium patches was used, with the PRF STP set to 1.4A for 15 minutes, generating 108V (Figure 1E).

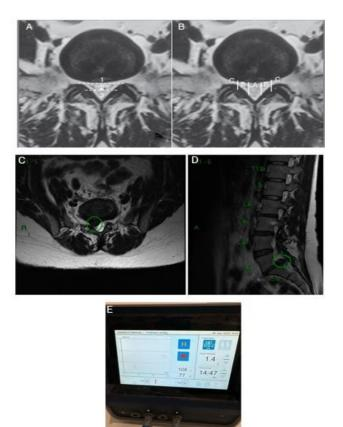

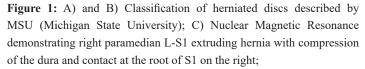

D) Degeneration of the segment and isthmic spondylolysis on the righ; E) Example of TC-STP PRF being applied to the lumbar degenerative disc disease with radiculopathy.

The procedure was repeated at 15 days and 6 weeks after the initial application, following intervals based on the therapeutic response, as described by Sluijter et al. in 2023, for a total of three sessions. The patient continued taking pregabalin as previously prescribed, but after the final session, the medication was discontinued when she reported being completely asymptomatic, with a VAS score of 0. Her right leg strength returned to normal (grade V), and she was able to gradually resume her favorite sport, beach tennis, which involves significant mechanical impact. At a follow-up consultation 30 days after the final session, she also reported improved mood and reduced anxiety, attributing part of these symptoms to her inability to engage in her favorite sport. After 24 months, the patient returned to our clinic with mild recurrence of pain, localized to the gluteal region without any radiation. Regardless, she still continued to engage in her usual sports activities without claudication or limitations. A new MRI (Figure 2) revealed significant improvement compared to the previous scan, showing the L5-S1 disc in better condition, though some early signs of degeneration were present in the L4-5 intervertebral disc. While this type of imaging progression is expected due to the natural

course of the disease, it is noteworthy that she remained symptom-free and clinically stable for an extended period.

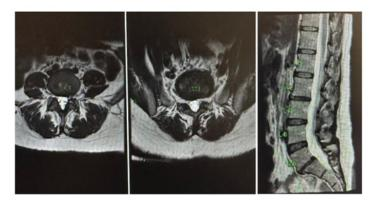

Figure 2: Recent Nuclear Magnetic Resonance Imaging demonstrating good evolution of herniated disc L5-S1.

5. Case 2 : Lumbar stenosis associated to L5-S1 herniated disc

J.A.R.G.M.A., a 43-year-old woman, presented with back pain radiating to the left posterior thigh, without numbness. Her pain worsened while sitting and she struggled to walk properly or maintain an upright position for prolonged periods. Despite the significant lumbar L5-S1 disc herniation identified on her MRI scan (Figure 3A), there were no clinical changes in strength or reflexes. The patient expressed strong concerns about surgery and invasive procedures, opting against surgery despite recommendation. We offered her the option of transcutaneous pulsed radiofrequency (PRF) using a Spring2® generator with large patches. The PRF STP was set at an amplitude of 1.0A and 61V for 15 minutes (Figure 3C). A total of three sessions were performed, with the second session two weeks after the first, and the final session 45 days after the initial treatment. After the final session, the patient was completely comfortable and pain-free, with a VAS score of 0. She was able to walk normally without any sensory or motor deficits, demonstrating excellent results up to 5 months after the onset of symptoms.

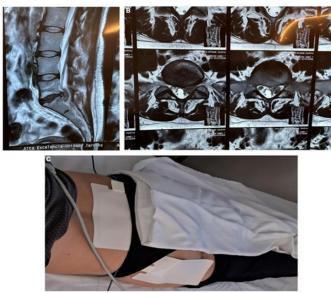

Figure 3: A) Huge L5-S1 central left disc herniation; B) MSU classification 3B, Pfirmann IV; C) Large patches positioned for the TCPRF STP in order to apply the electromagnetic field from the pain origin to the irradiation site.

6. Case 3: Cervical spine Degenerative Disease

M.M., a 44-year-old male ophthalmologist and surgeon, was referred to our clinic in São Paulo, Brazil, with complaints of cervical pain radiating to the left arm, accompanied by paresthesias and worsening pain at night. He reported a VAS score of 8 and numbness in his hands, which made it difficult to sleep and perform his work, as he requires precise hand movements for ophthalmic procedures. He had already undergone physiotherapy and used medications such as anti-inflammatories, painkillers, and pregabalin, all without improvement over three months.

He presented his MRI images (Figure 4). Since he was unable to take time off work for invasive treatments and desired an immediate solution, we suggested transcutaneous randomized pulsed radiofrequency (STP). After obtaining informed consent, we treated him with three sessions using two small patches (as shown in Figure 4C) for 15 minutes each, set to 0.8A and 45V. The second session took place 15 days after the first, and the final session occurred 45 days after the initial application. Thirty days after the last session, the patient returned with no pain (VAS 0) and no numbness, which had been his primary complaint. He reported sleeping well and being able to work without difficulty. At a follow-up visit 90 days later, he remained symptom-free and had no further complaints.

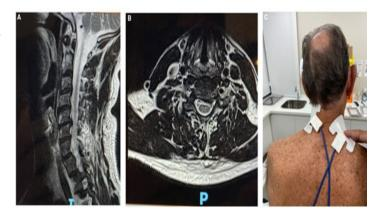

Figure 4: A) Nuclear Magnetic Resonance demonstrating left paramedian C5-6 disc herniation with contact at left nerve root; B) Degeneration of the segment and C3-4 bulging disc; C) Example of TC-pulsed radiofrequency application in cervical spine with small patches.

7. Case 4: Lumbar Disc herniation with compression and central stenosis

N.M., a 32-year-old woman, was referred to our clinic in São Paulo, Brazil, with complaints of low back pain radiating to the left lower limb, accompanied by numbness, which promoted difficulty sitting for extended periods at work. Her MRI revealed a large disc herniation at L4-5, compressing the central canal (Figure 5). After 30 days of

conventional conservative treatment without improvement, we offered, with her consent, the application of transcutaneous STP Radiofrequency as a therapeutic option. The treatment involved placing medium adhesive patches at the hernia level and along the sciatic path in the left buttock, where the pain was radiating. We used a Spring2® generator with medium patches, set at 1.4A for 15 minutes, delivering 108V of STP (Figure 5). The same procedure was repeated in 15 days, and 6 weeks after the first application, maintaining intervals based on the therapeutic response as previously described by Sluijter et al in 2023 [13], resulting in a total of 3 sessions. By the third visit for the final session, the patient was completely pain- free, with a VAS score of 0, no numbness, and had fully regained her ability to sit at work normally. At a follow-up evaluation 60 days later, she remained pain- free and continued to demonstrate excellent functional outcomes.

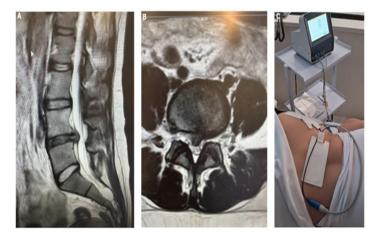

Figure 5: A) MRI revealed a large disc herniation at L4-5; B) Central canal compression; C) TC-PRF patches application for lumbar disc herniation with left limb irradiation.

8. Results

In this case series, we observed positive outcomes, particularly in terms of pain reduction or complete pain relief, with patients becoming asymptomatic within a short follow-up period, ranging from 60 days to 24 months. MRI images showed encouraging improvements after three sessions of transcutaneous PRF. In this small cohort, only one patient experienced recurrence after 24 months, presenting with mild gluteal pain but without any functional limitations and continuing normal activities.

9. Discussion

It is important to emphasize that, as with most medical procedures, these treatments do not offer guaranteed results. Instead, our objective is to offer patients a non-invasive, low-risk opportunity to alleviate symptoms, with reduced hospital demands. Should complaints or clinical signs persist, other options remain available, including invasive techniques using cannulas, endoscopic spine surgery, or in certain cases, larger surgical interventions such as decompression and fusion. It is worth noting that all patients in this study completed informed consent forms in accordance

with ethical guidelines for non-invasive techniques, acknowledging the minimal risks associated with these procedures. These treatments were chosen because patients did not wish to undergo invasive procedures at the time, and their clinical conditions allowed for such an attempt. While pulsed radiofrequency is supported by numerous studies showing positive outcomes lasting 6 to 8 months in various spinal disorders, there is limited experience with its transcutaneous application, particularly in its randomized form, known as STP. This technique lacks broad sample sizes with long-term follow-up, and further studies are needed to expand the evidence and produce more robust scientific results.

It is also understood that many pathologies can be resolved with conservative treatment, and some imaging changes may occur naturally over time. However, it is rare to observe sustained clinical improvement without resorting to more invasive therapies. Pulsed radiofrequency and STP aim to offer a treatment option that targets joints and nerve endings by stimulating inflammation control and redox effects, rather than merely blocking pain through neural lesions. By incorporating these techniques, we can enhance existing therapies and combine treatments to maximize results, with the hope of presenting innovative therapeutic solutions for many chronic pathologies linked to the unhealthy conditions of modern life.

10. Conclusion

Transcutaneous Randomized (STP) Pulsed Radiofrequency presents a promising adjuvant tool for the treatment of degenerative spine conditions, even in cases with large disc herniations. This approach has demonstrated pain reduction and improved mobility in this small cohort of patients. However, traditional surgical interventions remain the preferred option in cases involving sensory or motor neurological deficits or prolonged, persistent symptoms.

References

- Huang RY, Liao CC, Tsai SY, Yen CT, Lin CW, Chen TC, Lin WT, Chang CH, Wen YR. Rapid and Delayed Effects of Pulsed Radiofrequency on Neuropathic Pain: Electrophysiological, Molecular, and Behavioral Evidence Supporting Long-Term Depression. Pain Physician. 2017 Feb; 20(2): E269-E283. PMID: 28158164.
- Vanneste T, Van Lantschoot A, Van Boxem K, Van Zundert J. Pulsed radiofrequency in chronic pain. Curr Opin Anaesthesiol. 2017 Oct; 30(5): 577-582. doi: 10.1097/ACO.00000000000502. PMID: 28700369.
- Chakour MC, Gibson SJ, Bradbeer M, Helme RD. The effect of age on A delta- and C-fibre thermal pain perception. Pain. 1996 Jan; 64(1): 143-152. doi: 10.1016/0304-3959(95)00102-6. PMID: 8867257.
- SLUIJTER, Menno E.; VAN KLEEF, Maarten. Characteristics and mode of action of radiofrequency lesions. Current Review of pain, v. 2, n. 3, p. 143-150, 1998

Volume 14 Issue 2

- Cui Y, Shen H, Chen Y, Zhang W, Zhu J, Duan Z, Liao Z, Weiqiang L. Study on the process of intervertebral disc disease by the theory of continuum damage mechanics. Clin Biomech (Bristol, Avon). 2022 Aug; 98: 105738. doi: 10.1016/j.clinbiomech.2022.105738. Epub 2022 Aug 12. PMID: 35987169.
- SLUIJTER, Menno E. The effect of pulsed radiofrequency fields applied to the dorsal root ganglion: a preliminary report. Pain Clin, v. 11, p. 109-117, 1998
- Cho HK, Cho YW, Kim EH, Sluijter ME, Hwang SJ, Ahn SH. Changes in pain behavior and glial activation in the spinal dorsal horn after pulsed radiofrequency current administration to the dorsal root ganglion in a rat model of lumbar disc herniation: laboratory investigation. J Neurosurg Spine. 2013 Aug; 19(2): 256-63. doi: 10.3171/2013.5.SPINE12731. Epub 2013 Jun 7. PMID: 23746090.
- Sluijter ME, Teixeira A, Serra V, Balogh S, Schianchi P. Intraarticular application of pulsed radiofrequency for arthrogenic pain--report of six cases. Pain Pract. 2008 Jan-Feb; 8(1): 57-61. doi: 10.1111/j.1533-2500.2007.00172.x. PMID: 18211593.
- Erdine S, Bilir A, Cosman ER, Cosman ER Jr. Ultrastructural changes in axons following exposure to pulsed radiofrequency fields. Pain Pract. 2009.Nov- Dec; 9(6): 407-17. doi: 10.1111/j.1533-2500.2009.00317.x. Epub 2009 Sep 15. Erratum in: Pain Pract. 2010 May-Jun;10(3):264. PMID: 19761513.
- Filippiadis D, Tsochatzis A, Petsatodis E, Galanis S, Velonakis G, Giankoulof C, Kelekis A. Intra-Articular Application of Sluijter-Teixera Poisson Pulsed Radiofrequency in Symptomatic Patients with Knee Osteoarthritis: Focus upon Clinical Efficacy and Safety. Pain Res Manag. 2021 Feb 20; 2021: 5554631. doi: 10.1155/2021/5554631. PMID: 34518775; PMCID: PMC8433589.
- Schianchi PM, Sluijter ME, Balogh SE. The Treatment of Joint Pain with Intra-articular Pulsed Radiofrequency. Anesth Pain Med. 2013 Sep; 3(2): 250-5. doi: 10.5812/aapm.10259. Epub 2013 Sep 1. PMID: 24282777; PMCID: PMC3833041.
- Brasil LJ, Marroni N, Schemitt E, Colares J. Effects of Pulsed Radiofrequency on a Standard Model of Muscle Injury in Rats. Anesth Pain Med. 2020 Feb 4; 10(1): e97372. doi: 10.5812/ aapm.97372. PMID: 32309197; PMCID: PMC7144246.
- Sluijter ME, Teixeira A, Vissers K, Brasil LJ, van Duijn B. The Anti- Inflammatory Action of Pulsed Radiofrequency-A Hypothesis and Potential Applications. Med Sci (Basel). 2023 Sep 10; 11(3): 58. doi: 10.3390/medsci11030058. PMID: 37755161; PMCID: PMC10536902.
- Papa A, Di Dato MT, Lo Bianco G, Gazzerro G, Salzano AM, Di Costanzo E, Tammaro D, Schatman ME, Varrassi G. Intraarticular STP Radiofrequency for Painful Osteoarthritis in the Knee: A Retrospective Single Center Analysis. J Pain Res. 2021 Aug 13; 14: 2441-2447. doi: 10.2147/JPR. S317569. PMID: 34413678; PMCID: PMC8370597.
- 15. Jorge DMF, Huber SC, Rodrigues BL, Da Fonseca LF, Azzini GOM, Parada CA, Paulus-Romero C, Lana JFSD. The Mechanism of Action between Pulsed Radiofrequency and Orthobiologics: Is There a Synergistic Effect? Int J Mol Sci. 2022 Oct 3; 23(19): 11726. doi:

10.3390/ijms231911726. PMID: 36233026; PMCID: PMC9570243.

- Sam J, Catapano M, Sahni S, Ma F, Abd-Elsayed A, Visnjevac O. Pulsed Radiofrequency in Interventional Pain Management: Cellular and Molecular Mechanisms of Action - An Update and Review. Pain Physician. 2021 Dec; 24(8): 525-532. PMID: 34793641.
- Huygen F, Patijn J, Rohof O, Lataster A, Mekhail N, van Kleef M, Van Zundert J. 9. Painful shoulder complaints. Pain Pract. 2010 Jul-Aug; 10(4): 318-26. doi: 10.1111/j.1533-2500.2010.00389.x. Epub 2010 Apr 27. PMID:20456651.
- Rohof OJ. Radiofrequency treatment of peripheral nerves. Pain Pract. 2002, Sep; 2(3): 257-60. doi: 10.1046/j.1533-2500.2002.02033.x.P MID:17147740.
- Zhu Q, Yan Y, Zhang D, Luo Q, Jiang C. Effects of Pulsed Radiofrequency on Nerve Repair and Expressions of GFAP and GDNF in Rats with Neuropathic Pain. Biomed Res Int. 2021 Sep 17; 2021: 9916978. doi: 10.1155/2021/9916978. PMID: 34580641; PMCID: PMC8464411.
- Teixeira A, Sluijter ME. Intradiscal high-voltage, long-duration pulsed radiofrequency for discogenic pain: a preliminary report. Pain Med. 2006 Sep- Oct; 7(5): 424-8. doi: 10.1111/j.1526-4637.2006.00138.x. PMID: 17014601.
- Cahana A, Vutskits L, Muller D. Acute differential modulation of synaptic transmission and cell survival during exposure to pulsed and continuous radiofrequency energy. J Pain. 2003 May; 4(4): 197-202. doi: 10.1016/s1526- 5900(03)00554-6. PMID: 14622704.
- Migliore, Michele, and P. Lansky. "Computational model of the effects of stochastic conditioning on the induction of long-term potentiation and depression." Biological cybernetics 81.4 (1999): 291-298.
- 23. Ristmägi A, Jauhiainen OP, Suominen S, Heikkilä HV. The efficacy of pulsed radiofrequency stimulation of the glenohumeral joint and suprascapular nerve for chronic shoulder pain and function compared to physiotherapy and exercise program without pain management. Arch Clin Trials. 2021; 1(2): 1-6
- Taverner, Murray G. MBBS, FRCA, FANZCA, Grad Dip (PM), FFPMANZCA, FIPP*; Ward, Tarin L. MBBS†; Loughnan, Terence E. MBBS, FANZCA†. Transcutaneous Pulsed Radiofrequency Treatment in Patients with Painful Knee Awaiting Total Knee Joint Replacement. The Clinical Journal of Pain 26(5):p 429-432, June 2010. | DOI: 10.1097/AJP.0b013e3181d92a87
- Teixeira A, Sluijter ME. Intravenous application of pulsed radiofrequency-4 case reports. Anesth Pain Med. 2013 Summer; 3(1): 219-22. doi: 10.5812/aapm.10242. Epub 2013 Jul 1. PMID: 24223366; PMCID: PMC3821152.
- Cosman ER Jr, Cosman ER Sr. Electric and thermal field effects in tissue around radiofrequency electrodes. Pain Med. 2005 Nov-Dec; 6(6): 405-24. doi: 10.1111/j.1526-4637.2005.00076.x. PMID: 16336478.
- Zhao M. Electrical fields in wound healing-An overriding signal that directs cell migration. Semin Cell Dev Biol. 2009 Aug; 20(6): 674-82. doi: 10.1016/j.semcdb.2008.12.009. Epub 2008 Dec 25. PMID: 19146969.

Volume 14 Issue 2

ı

Annals of Clinical and Medical Case Reports

 Taverner M, Loughnan T. Transcutaneous pulsed radiofrequency treatment for patients with shoulder pain booked for surgery: a double-blind, randomized controlled trial. Pain Pract. 2014 Feb; 14(2): 101-8. doi: 10.1111/papr.12059. Epub 2013 Apr 8. PMID: 23560519.